

# Asian Journal of Case Reports in Medicine and Health

Volume 7, Issue 1, Page 131-135, 2024; Article no.AJCRMH.121964

# Pleural Effusion as a Rare Manifestation of CML: Report of a Case

# Rahul Shil a++\* and Shreyasee Das b#

<sup>a</sup> Department of MSN (Neuroscience), Sapthagiri Institute of Medical Sciences and Research Centre, Bengaluru, India.

<sup>b</sup> Department of Nursing Sciences, Mount shepherd College of Nursing, Bengaluru, India.

#### Authors' contributions

This work was carried out in collaboration between both authors. Both authors read and approved the final manuscript.

#### Article Information

#### **Open Peer Review History:**

This journal follows the Advanced Open Peer Review policy. Identity of the Reviewers, Editor(s) and additional Reviewers, peer review comments, different versions of the manuscript, comments of the editors, etc are available here:

https://www.sdiarticle5.com/review-history/121964

Received: 27/06/2024 Accepted: 29/08/2024

Published: 02/09/2024

Case Report

## **ABSTRACT**

Chronic myeloid leukemia has the highest prevalence rate among all the oncological cases around the globe. It possesses a very significant risk to the public in various forms. About 1 person in 526 will get CML in their lifetime. Nowadays, it's very challenging to understand the proper symptoms of these diseases. However, chronic myeloid leukemia with pleural effusion is extremely uncommon and poorly understood. We report a case of a 45-year-old female patient diagnosed with bilateral pleural effusion and chronic myeloid leukemia.

Keywords: Chronic myeloid leukemia; case report; cytology; pleural effusion.

Cite as: Shil, Rahul, and Shreyasee Das. 2024. "Pleural Effusion As a Rare Manifestation of CML: Report of a Case". Asian Journal of Case Reports in Medicine and Health 7 (1):131-35. https://journalajcrmh.com/index.php/AJCRMH/article/view/199.

<sup>++</sup> Associate Professor & Ph.D. Researcher;

<sup>#</sup> Assistant Lecturer;

<sup>\*</sup>Corresponding author: E-mail: Shil.rahul06@gmail.com;

## 1. INTRODUCTION

One of the rarest kinds of bone marrow carcinoma is chronic myeloid leukemia. However, CML associated pleural effusion is a rare phenomenon [1]. Leukemic infiltration into the pleura, extra-medullary hematopoiesis, nonmalignant reasons, medications, etc. are some of the potential reasons for exudative pleural effusion in CML patients. Therefore, the exact mechanism of such occurrences is not yet known. [2,3]. This particular form of blood cancer starts in the myeloid cells, or stem cells, found in the bone marrow. Excess myeloblasts in the bone marrow and blood are indicative of this slowgrowing malignancy. Chronic myeloid leukemia is also called chronic myelogenous leukemia and chronic granulocytic leukemia. It mainly affects the old adults, and it very rarely occurs in the children, despite the fact that the fact that it can occur at any age [4-6]. Many people with chronic myeloid leukemia can have a normal life span due to the advancement in the medications. This chronic myeloid leukemia is relatively common amongst the people around. The annual incidence rate of chronic myeloid leukemia in India is reported to be 0.8 to 0.22 per 100, population. The epidemiology varied across age groups, with an increased incidence of older individuals.4 A very long time is required for chronic myeloid leukemia to get worse. Many people learn that they have CML after routine blood test results. The symptoms affecting chronic myeloid leukemia are fatigue or weakness, shortness of breath (dyspnea). fever. sweats, unexplained weight loss, abdominal swelling or discomfort, and always feeling full stomach. One of the worst outcomes could be CML with pleural effusion, which understood is still less among medical fraternity. But the report suggests that dasatinib may have an effective result on CML, but its use can also be associated with pleural effusion, which can range from mild to moderate [5].

# 2. CASE REPORT

A 45-year-old female was admitted in the Max Healthcare hospital in the oncology department on February 1st, 2023, with a chief complaint of hair fall, skin infection, dry cough, epigastric pain, and vomiting. where she is diagnosed as chronic myeloid leukemia with bilateral pleural effusion.

# 2.1 Clinical Findings

On examination, the patient was found conscious with skin rashes in the entire body. The vital sign recorded was Weight: 47 kg, Height: 147 cm. BMI: 21.75 BP: 100/70 Temperature: 98°F Pulse: 86/min Respiration: 22/min SpO2: 99%. Furthermore, the patient also had a complaint of repeated diarrhea.

# 2.2 Diagnostic Assessment

All the relevant emergency investigations were done on the arrival of the patient. The blood test report showed CBC 10.9/12.8/162. creatinine 0.63, uric acid level 4.4 OT/PT-42/34, TB/DB-0.5/0.16, TSH 1.2, CRP 8.0 mg/l, total bilirubin 1.31 mg/dl, SGOT 150 U/L, and SGPT 121 U/L. The HB level of the patient was 8.2, packed cell volume is 27.6, and the RBC count as seen was 2.8. A pleural fluid specimen was tested by GeneXpert ultra (next generation) MTB with rifampicin resistance, semiquantitative test that shows Mycobacterium tuberculosis is found in a very low number and also the patient is rifampicin resistant. Echocardiography results show: ? ACHD. OS ASD 15mm with left to right shunt, moderate TR, moderate pulmonary artery hypertension, and normal biventricular function. USG whole abdomen shows minimal ascites along with right-sided minimal pleural effusion. Furthermore, chest x-rays revealed bilateral pleural effusion along with mild groundglass opacities in the bilateral lower zone. Mild cardiomegaly was also seen during the chest Xray. Furthermore, HRCT thorax findings show the right lower lobe is having segmental collapse, bilateral diffuse perihilar ground glass opacities with smooth interlobular septal thickening, bilateral moderate pleural effusion with extension along the oblique fissure, and a calcified right hilar with a lower right paratracheal lymph node. Pleural fluids for ADA (right side) were 27.0 U/L and left side was 26.0 U/L. However, the gram stain report shows there were no organisms. Above all, after further investigation, bilateral grade-I medical renal disease, and cholelithiasis were also observed in the patient.

## 2.3 Therapeutic Intervention

The patient was prescribed Tab Dasatinib (Invista) 50 mg OD X 3 months, Tab Shelcal 500 mg OD X 3 months, Cap D-Rise 60k once a month, Tab Rosuvas 10 mg OD (HS) X 3 months, and Tab Vertin 8 mg SOS for vertigo. Furthermore, the patient was also undergoing pigtail drainage (Dasatinib-induced?).

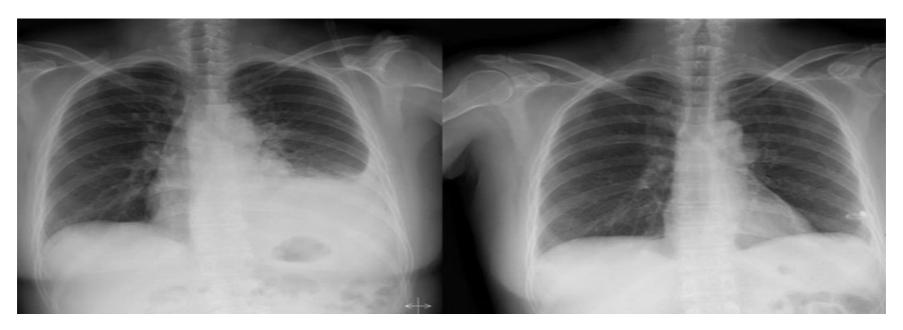

Fig. 1. Chest PA showing the amount of Bilateral pleural effusion with pigtail catheter insertion site

#### 3. DISCUSSION

Chonic myeloid leukemia is a very slowprogressing blood and bone marrow disease that mainly takes place during middle age and is very rare in children. In these too many blood stem cells transform into a type of WBC, which is known as the granulocytes. These abnormal granulocytes do not have the capability to form healthy white blood cells. These white blood cells can also be termed leukemic cells [6]. The Philadelphia chromosome, which means change in gene mutation, is very common among the chronic myeloid leukemia patients. This mainly results in bone marrow making a protein called tyrosine kinase that causes too many stem cells to become wbc (granulocytes or blasts) [7]. The physical examination, history collection, complete blood count with differential, blood chemical testing, bone marrow aspiration, and biopsy are the diagnostic procedures performed to analyze the blood and bone marrow. Some other tests are there that can be done on the samples of the blood or bone marrow tissues that are removed. They are called the cytogenic analysis, FISH (Fluorescense in situ hybridization), and reverse transcription polymerase chain reaction test (RT-PCR). The factors that can affect the prognosis (chance of recovery) are the patient's age, the phase of CML, and the number of blasts in the blood or bone marrow. There are some different phases of chronic myeloid leukemia; they are most probably the chronic phase, the accelerated phase, and the blastic phase. Chronic phase is something where less than 10 percent of the cells in the blood and bone marrow are the blast cells. Standard treatment mainly works in these. Next comes the accelerated phase, during which 10-19% of the bone marrow and blood cells are blast cells. Visibility of the symptoms starts at this stage [8] and last phase is the blastic phase, in which at least 20% of the cells in bone marrow or blood are blast cells. During these stages, the blast cells begin to spread to the body's other organs. The primary treatment for chronic myeloid leukemia is targeted therapy, which involves the use of medications [9] or other substances that target particular cancer cells while causing the least amount of damage to healthy cells. Tyrosine kinase inhibitors are the medications that are typically used to treat this condition (TKIs). Next is immunotherapy, highdose chemotherapy combined with a stem cell transplant, donor lymphocyte infusion (DLI), and chemotherapy, which is a very successful treatment for chronic myeloid leukemia. DLI is a post-stem cell transplantation therapy choice. In

these, healthy lymphocytes from the donor of the stem cell transplant are infused into your bloodstream [10]. The remaining cancer cells are killed by these donor lymphocytes. Splenectomy is also could be beneficial in some cases where surgically the spleen will be removed. The treatment protocol depends on which phase the patient is in [4,7,9] pleural effusion is common in some types of cancer, but CML with pleural effusion is considered a very poor outcome indicator, and there is no proper treatment protocol to counter the problem. However, the symptoms can be managed by thoracocentesis and chemotherapy for underlying CML and pleurodesis [11].

#### 4. CONCLUSION

CML with pleural effusion is a very rare condition that might affect the patient's physical and mental wellbeing drastically. Further research is important to unfold the mystery about the presented condition. Awareness among the cytopathologist, oncologist, and oncosurgeon about the condition is very important to diagnose the disease correctly along with the pleural fluid interpretation to avoid false reports. In addition to this, a multidisciplinary healthcare approach should be taken along with medical treatment for optimal care.

## **DISCLAIMER (ARTIFICIAL INTELLIGENCE)**

Author(s) hereby declare that NO generative Al technologies such as Large Language Models (ChatGPT, COPILOT, etc) and text-to-image generators have been used during writing or editing of manuscripts.

# CONSENT

As per international or university standards, the patient's written consent has been collected and preserved by the author(s).

# **ETHICAL APPROVAL**

Ethical approval was obtained from the institutional ethical committee and the hospital ethical committee.

# **COMPETING INTERESTS**

Authors have declared that no competing interests exist.

# **REFERENCES**

1. Nuwal Paras, Dixit Ramakant, Dargar Prateek, George, Jacob. Pleural effusion as the initial manifestation of chronic

- myeloid leukemia: Report of a case with clinical and cytologic correlation. Journal of Cytology. 2012;29(2):152-154, Accessed On:Apr–Jun 2012. |
- DOI: 10.4103/0970-9371.97165
- Nuwal P, Dixit R, Dargar P, George J. Pleural effusion as the initial manifestation of chronic myeloid leukemia: Report of a case with clinical and cytologic correlation. J Cytol. 2012;29 (2):152-4. DOI: 10.4103/0970-9371.97165.

PMID: 22787303; PMCID: PMC3391803.

- 3. Bhat Archana S, Nazar Rahma, Mascarenhas Don Gregory, Prasad Krishna, Kulkarni Manjunath Jeevanna. Pleural effusion as the presenting feature in chronic myeloid leukemia. Muller Journal of Medical Sciences and Research. 2023;14(2):150-152.
  - DOI: 10.4103/mjmsr.mjmsr\_51\_23
- 4. Chronic myelogenous leukemia Symptoms and causes Mayo Clinic. Mayo Clinic; 2023.
  Available:https://www.mayoclinic.org/disea ses-conditions/chronic-myelogenous-leukemia/symptoms-causes/syc-20352417
- Professional CCM. Chronic Myeloid Leukemia (CML) [Internet]. Cleveland Clinic. Available:https://my.clevelandclinic.org/hea lth/diseases/21845-chronic-myelogenousleukemia-cml
- 6. NCI. Dictionary of Cancer Terms [Internet]. Cancer.gov.

- Available:https://www.cancer.gov/publications/dictionaries/cancer-terms/def/chronic-myeloid-leukemia
- 7. Chronic Myelogenous Leukemia Treatment [Internet]. Cancer.gov. 2023.
  Available:https://www.cancer.gov/types/leukemia/patient/cml-treatment-pdq
- 8. Cortes JE, Jimenez CA, Mauro MJ, Geyer A, Pinilla-Ibarz J, Smith BD. Pleural effusion in dasatinib-treated patients with Chronic Myeloid Leukemia in Chronic Phase: Identification and Management. Clinical Lymphoma Myeloma & Leukemia. 2017;17(2):78–82.

  Available:https://doi.org/10.1016/j.clml.2016.09.012
- Sawyers CL. Chronic myeloid leukemia. N Engl J Med. 1999;340 (17):1330-40.
   DOI: 10.1056/NEJM199904293401706.
   PMID: 10219069.
- 10. Elias Jabbour, Hagop Kantarjian. Chronic mveloid leukemia: 2018 update diagnosis, and monitoring, therapy American Journal of haematology therapy and monitoring. 2018;93(3):442-459.
- Nuwal P, Dixit R, Dargar P, George J. Pleural effusion as the initial manifestation of chronic myeloid leukemia: Report of a case with clinical and cytologic correlation. Journal of Cytology. 2012;29 (2):152.

Available:https://doi.org/10.4103/0970-9371.97165

**Disclaimer/Publisher's Note:** The statements, opinions and data contained in all publications are solely those of the individual author(s) and contributor(s) and not of the publisher and/or the editor(s). This publisher and/or the editor(s) disclaim responsibility for any injury to people or property resulting from any ideas, methods, instructions or products referred to in the content.

© Copyright (2024): Author(s). The licensee is the journal publisher. This is an Open Access article distributed under the terms of the Creative Commons Attribution License (http://creativecommons.org/licenses/by/4.0), which permits unrestricted use, distribution, and reproduction in any medium, provided the original work is properly cited.

Peer-review history:
The peer review history for this paper can be accessed here:
https://www.sdiarticle5.com/review-history/121964